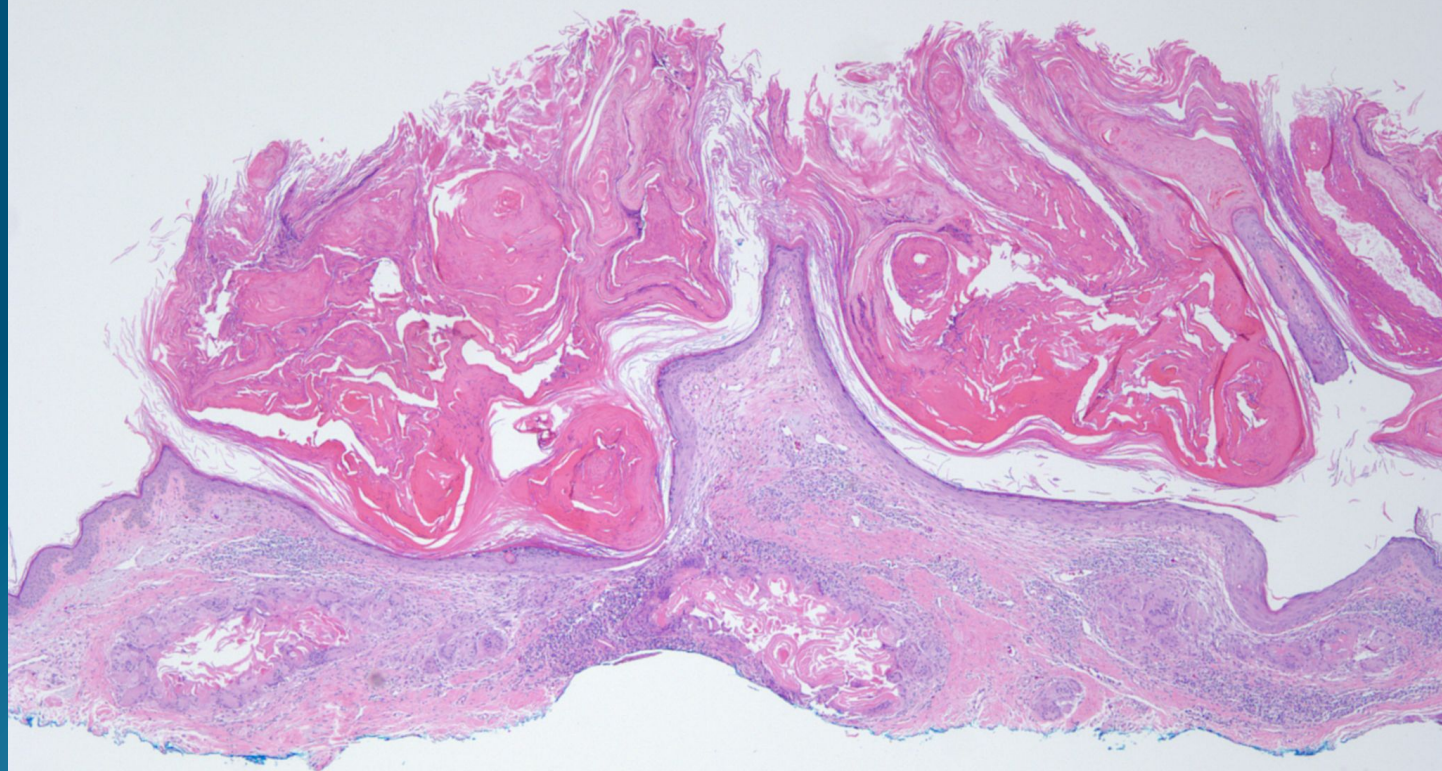
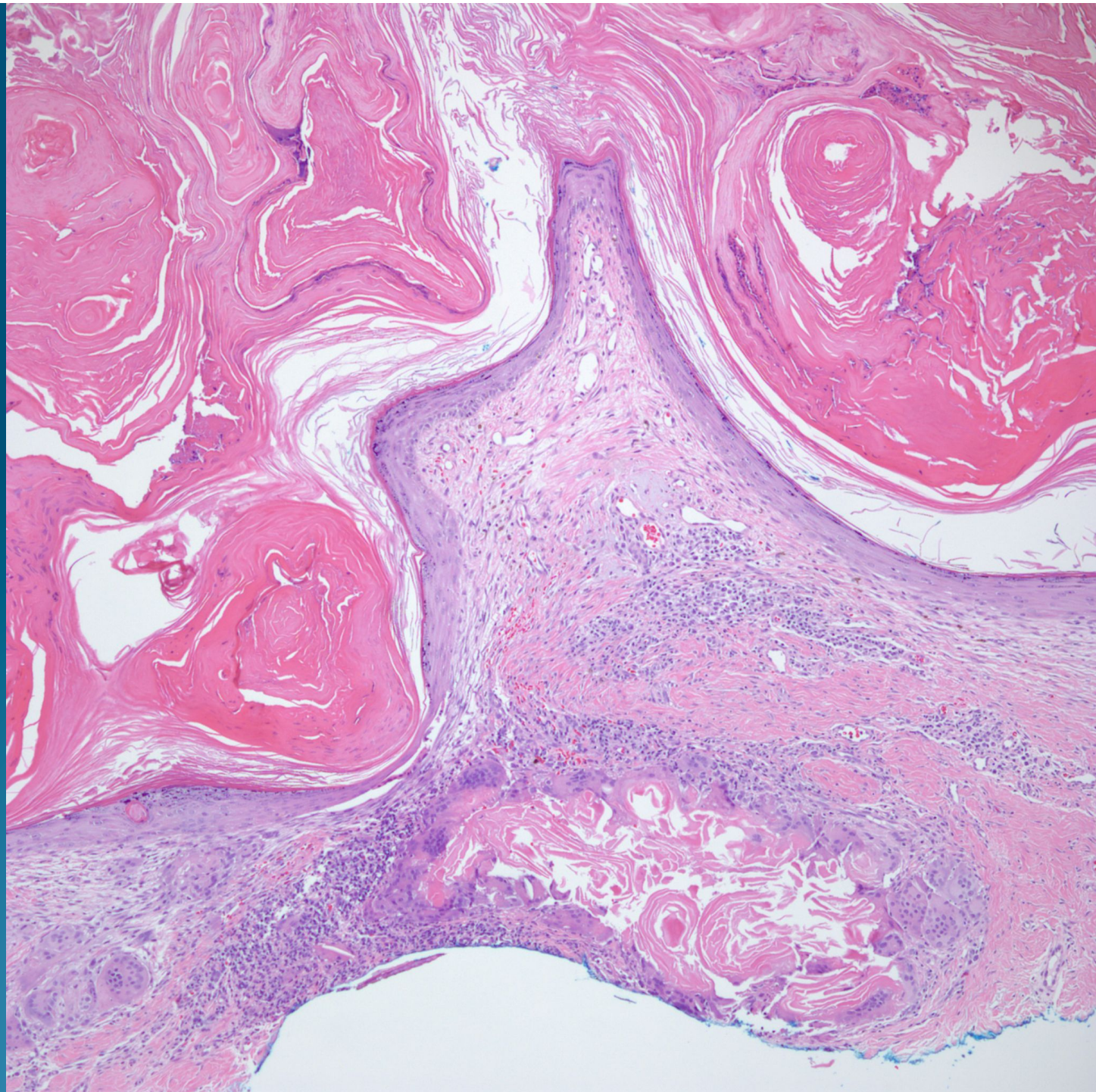
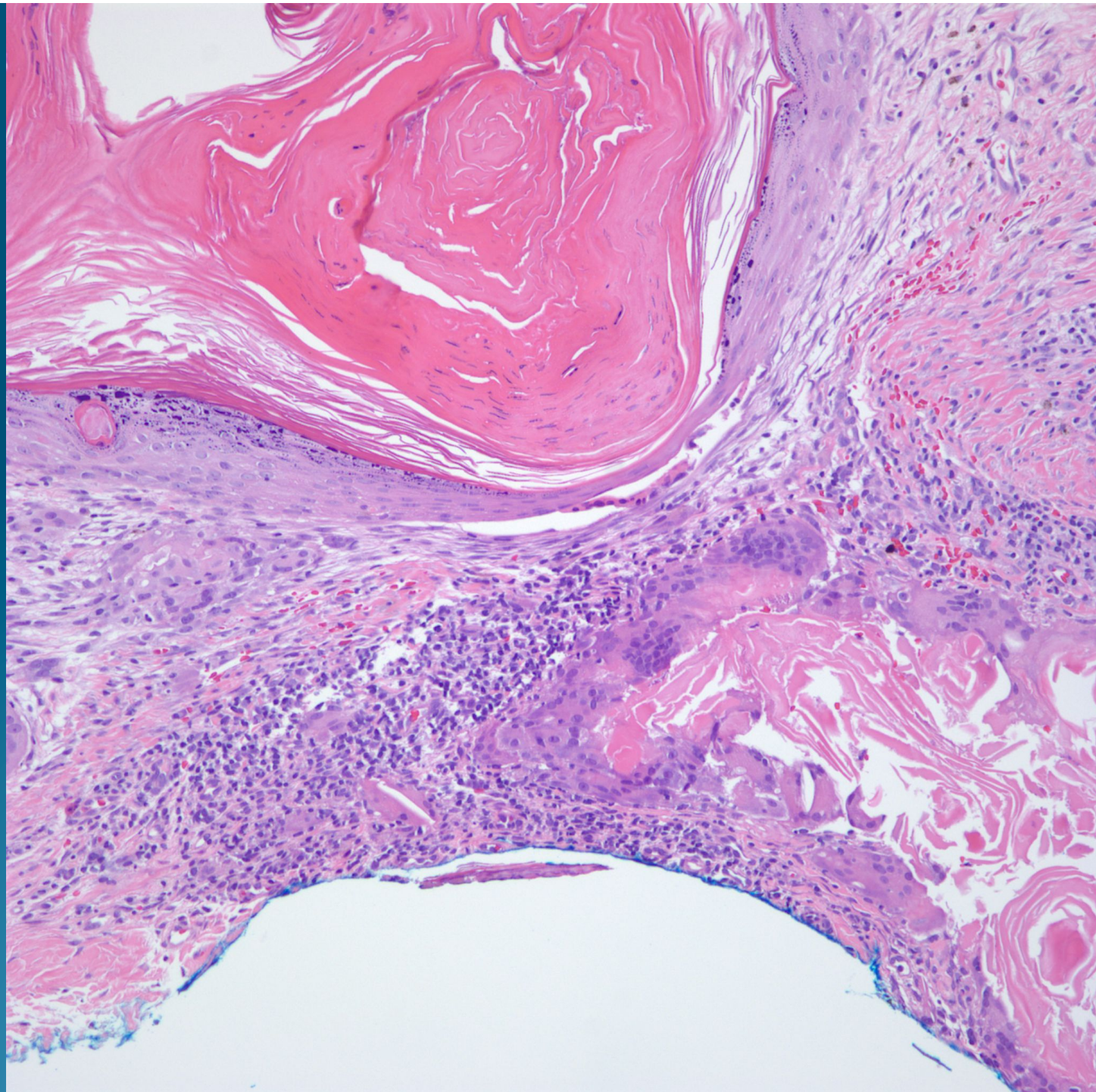
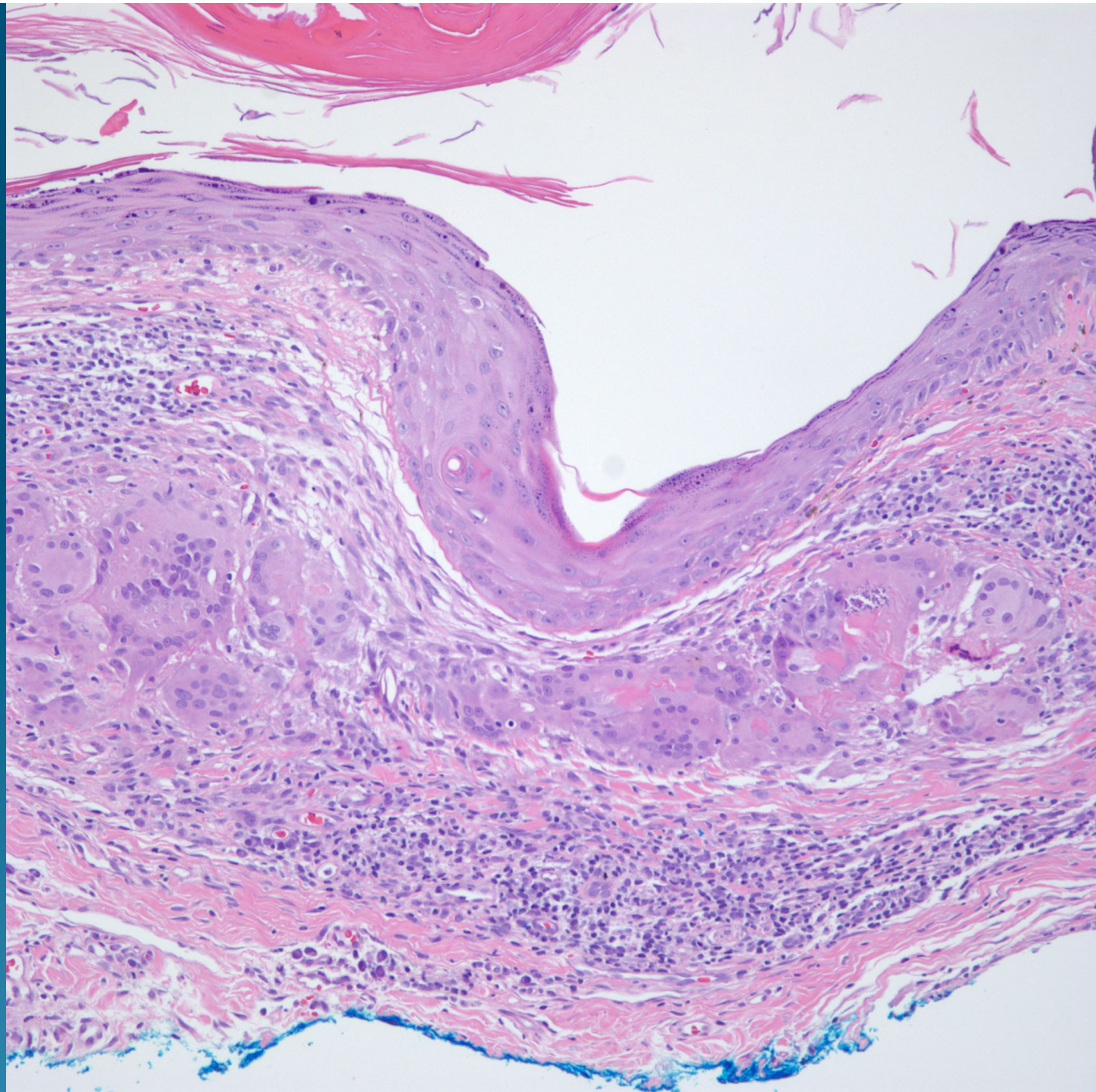




Regressed Keratoacanthoma

Remnant of crateriform architecture



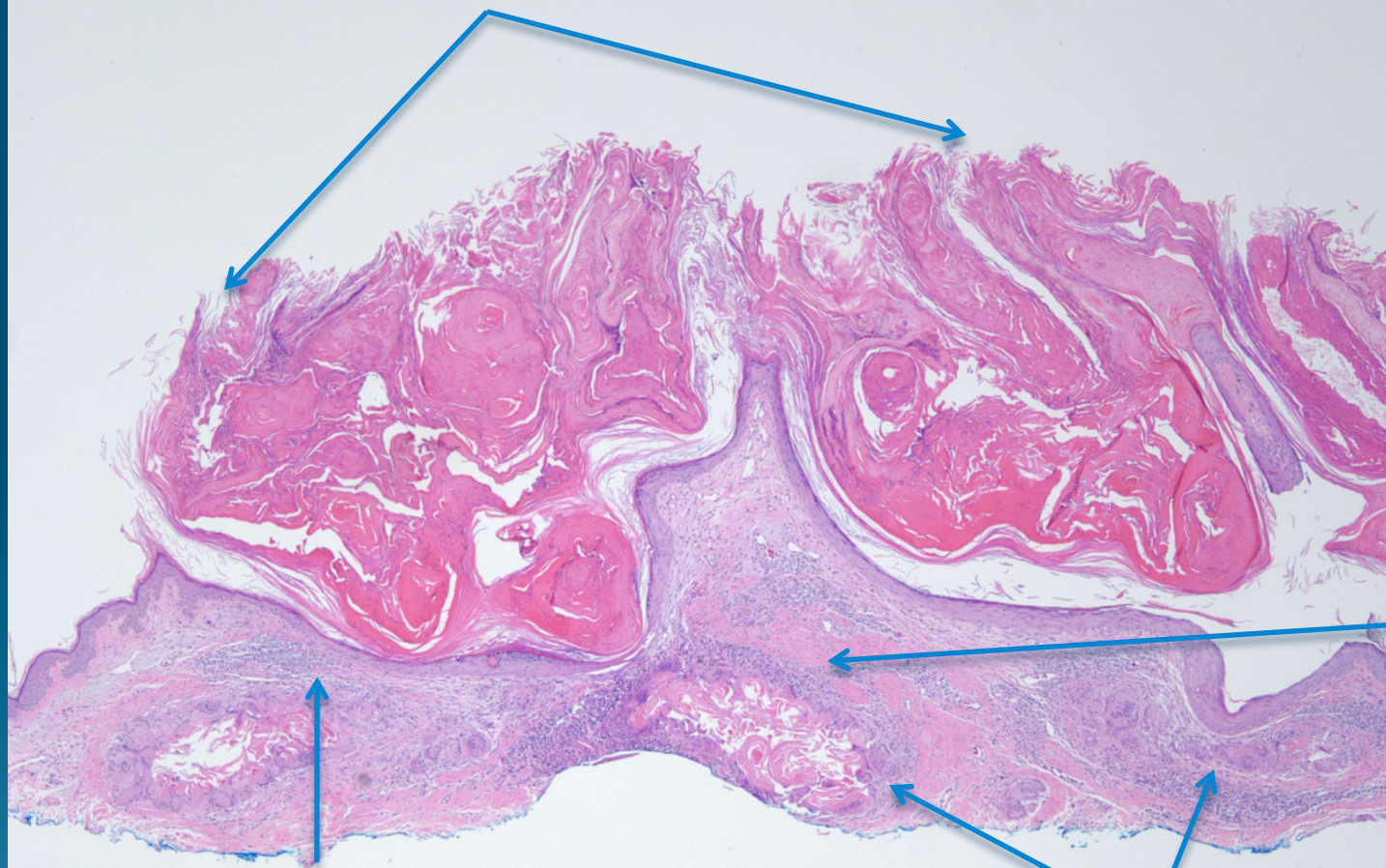

Scar

Lichenoid inflammatory infiltrate

Keratin granuloma